Question				Marking details	Marks Available					
					AO1	AO2	AO3	Total	Maths	Prac
	(c)	(i)		 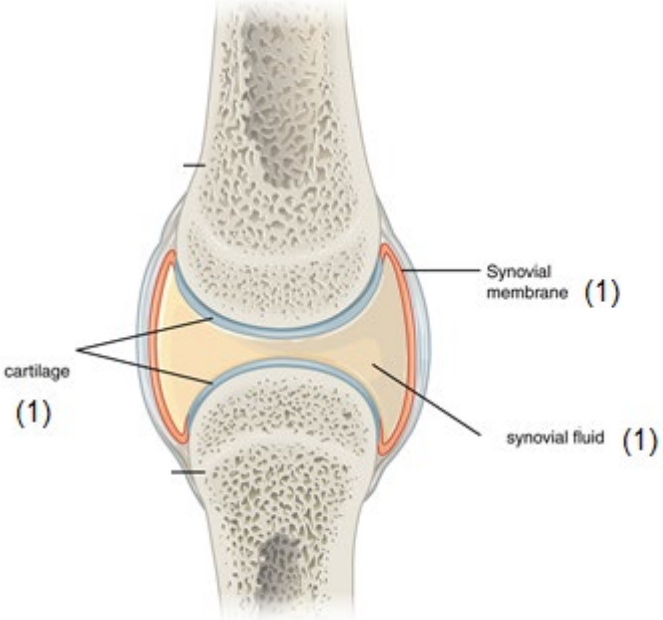 The diagram shows a cross-section of a synovial joint. Two bones are visible, with a layer of yellow cartilage between them. The joint is surrounded by a blue synovial membrane. The space between the bones is filled with a yellowish synovial fluid. Labels with leader lines point to the synovial membrane (1), cartilage (1), and synovial fluid (1).	3			3		
		(ii)		increases friction in the joint (1) (Will be painful if) bones rub together (1)		2		2		
		(iii)		Compound	1			1		
				Question 4 total	4	10	2	16	8	10